SPINAL DISC DISORDERS

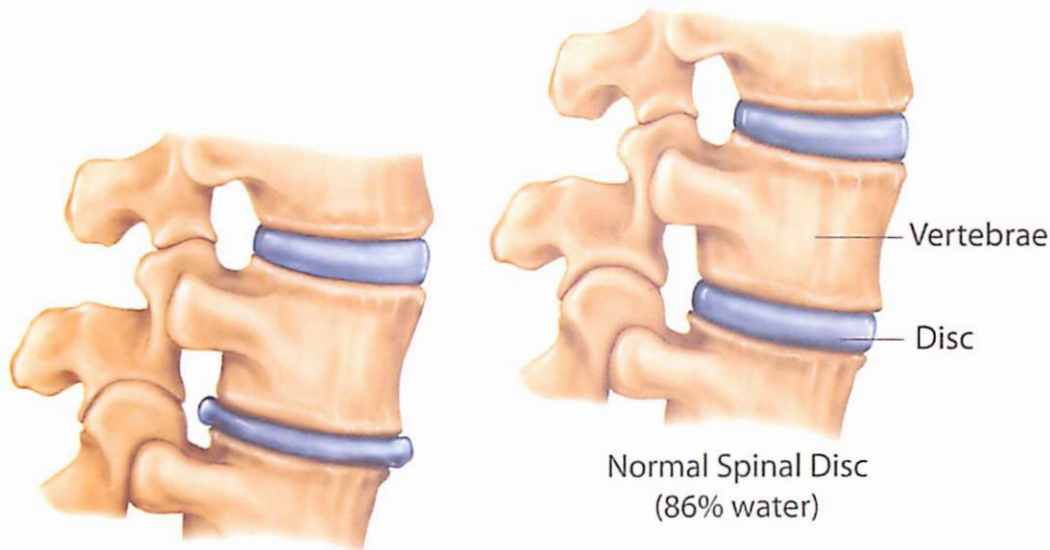

STAGE 1:
Bulging Disc



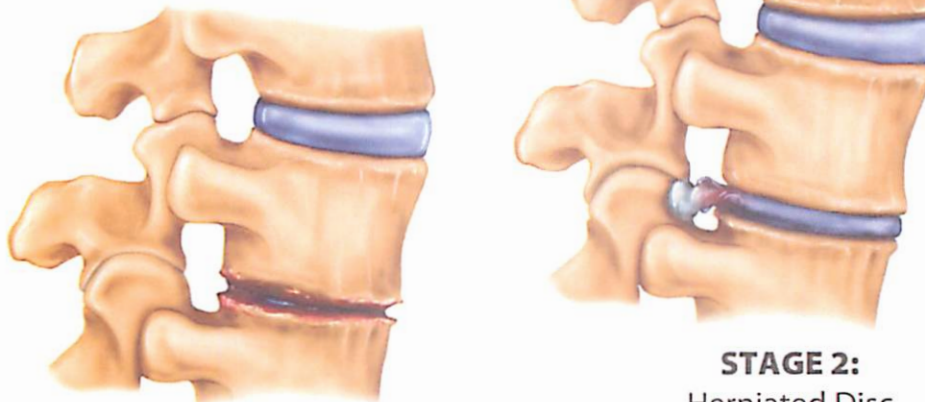

STAGE 3:
Advanced Degeneration

**Pump Mechanism
of Disc Nutrition**
Circulation of water,
oxygen, and nutrients
in and out of the disc



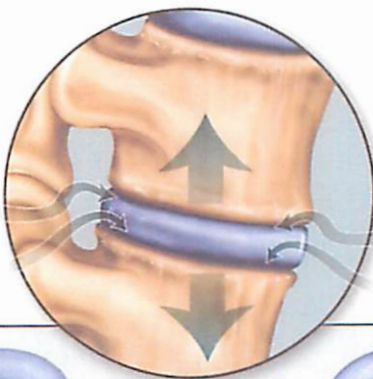

MRI of Normal
Spinal Disc



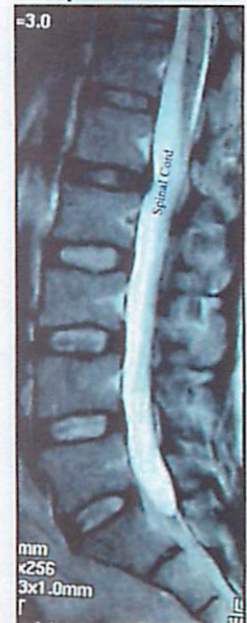

MRI of Herniated
Spinal Disc



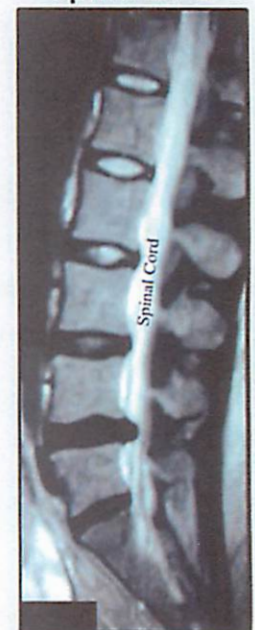

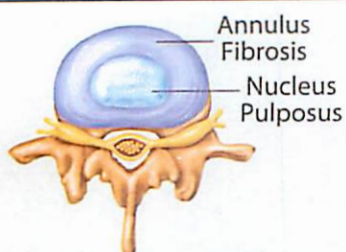

Normal



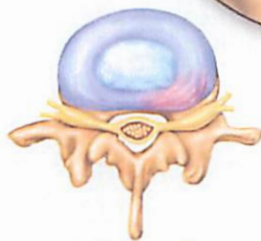

Annular Tear



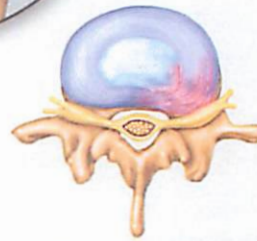

Bulging Disc



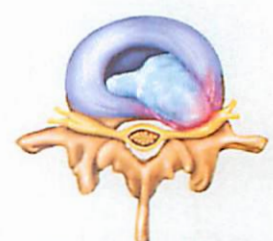

Herniated Disc

Dr. Ramah Wagner B.S., D.C, F.I.A.M.A., D.C.R.C.

352.589.5443 | 2775 S. Bay Street | Eustis, FL 32726